

UNIVERSIDADE ESTADUAL DE CAMPINAS  
SISTEMA DE BIBLIOTECAS DA UNICAMP  
REPOSITÓRIO DA PRODUÇÃO CIENTÍFICA E INTELECTUAL DA UNICAMP

**Versão do arquivo anexado / Version of attached file:**

Versão do Editor / Published Version

**Mais informações no site da editora / Further information on publisher's website:**

<https://www.medoraljced.com/medoral/revista/2021/November/26/>

**DOI: 10.4317/medoral.24708**

**Direitos autorais / Publisher's copyright statement:**

©2021 by Medicina Oral S.L.. All rights reserved.

DIRETORIA DE TRATAMENTO DA INFORMAÇÃO

Cidade Universitária Zeferino Vaz Barão Geraldo

CEP 13083-970 – Campinas SP

Fone: (19) 3521-6493

<http://www.repositorio.unicamp.br>

## Oral Kaposi sarcoma development is associated with HIV viral load, CD4+ count and CD4+/CD8+ ratio

Rosa Hiolanda Abreu de Sousa <sup>1,2</sup>, Lucas Lacerda de Souza <sup>1,2</sup>, Pablyanne Tereza Louzada Guedes <sup>1,2</sup>, Ana Carolina Prado-Ribeiro <sup>1,3</sup>, Leticia Rodrigues-Oliveira <sup>1</sup>, Thaís Bianca Brandão <sup>3</sup>, Barbara Waleria Gonçalves Alves <sup>2</sup>, Márcio Ajudarte Lopes <sup>1</sup>, Alan Roger Santos-Silva <sup>1</sup>, Julius Caesar Mendes Soares Monteiro <sup>4</sup>, Thaís Tapajós Gonçalves <sup>5</sup>, Oslei Paes de Almeida <sup>1</sup>, Flavia Sirotheau Correa Pontes <sup>2</sup>, Hélder Antônio Rebelo Pontes <sup>1,2</sup>

<sup>1</sup> Oral Diagnosis Department (Pathology and Semiology), Piracicaba Dental School University of Campinas (UNICAMP), Brazil

<sup>2</sup> Oral Pathology Department, João de Barros Barreto University Hospital (JBBUH), Federal University of Pará (UFPA), Belém, Brazil

<sup>3</sup> Dental Oncology Service, Instituto do Câncer do Estado de São Paulo (ICESP-FMUSP), Brazil

<sup>4</sup> Infectious and Parasitic Diseases Department, João de Barros Barreto University Hospital (JBBUH), Federal University of Pará (UFPA), Belém, Brazil

<sup>5</sup> General Surgery Department, João de Barros Barreto University Hospital (JBBUH), Federal University of Pará (UFPA), Belém, Brazil

### Correspondence:

João de Barros Barreto University Hospital  
Department of Surgery and Oral Pathology  
Mundurucus Street, nº 4487  
Zip Code 66073-000, Belém, Pará, Brazil  
harp@ufpa.br

Received: 02/03/2021  
Accepted: 27/09/2021

Sousa RH, Souza LL, Guedes PT, Prado-Ribeiro AC, Rodrigues-Oliveira L, Brandão TB, *et al.* Oral Kaposi sarcoma development is associated with HIV viral load, CD4+ count and CD4+/CD8+ ratio. Med Oral Patol Oral Cir Bucal. 2021 Nov 1;26 (6):e748-53.

Article Number: 24708 <http://www.medicinaoral.com/>  
© Medicina Oral S. L. C.I.F. B 96689336 - pISSN 1698-4447 - eISSN: 1698-6946  
eMail: [medicina@medicinaoral.com](mailto:medicina@medicinaoral.com)

### Indexed in:

Science Citation Index Expanded  
Journal Citation Reports  
Index Medicus, MEDLINE, PubMed  
Scopus, Embase and Emcare  
Índice Médico Español

### Abstract

**Background:** Kaposi's sarcoma (KS) is an uncommon, multifocal and angioproliferative lesion, which demonstrates a poor prognosis. The aim of the present research was to explore the association of HIV viral load, CD4+ and CD8+ counts and the CD4+/CD8+ ratio on the risk of oral Kaposi's sarcoma (KS) development.

**Material and Methods:** A total of 62 patients were retrieved from March 2008 to October 2020 from the files of two oral pathology centres. Clinical, laboratory and follow-up data were retrieved from their medical files. Poisson regression was used to explore the role of history of immunosuppression and its association with oral KS development. A *P-value* <0.05 was considered significant.

**Results:** Sixty-two patients were included in the present study (32 with oral KS and 30 with no presentation of lesions anywhere on the body). Patients with oral KS presented a mean age of 32.6 years, and male patients were more affected. The hard palate (15 cases; 46.8%) was the main anatomical site affected. The lesions were mostly presented as swellings (13 cases; 40.6%) and nodules (12 cases; 37.5%). Systemic manifestations were also observed, including candidiasis (4 cases; 12.5%), bacterial infection (3 cases; 9.3%), tuberculosis (3 cases; 9.3%), herpes simplex (3 cases; 9.3%) and pneumonia (3 cases; 9.3%). A significant correlation was observed between HIV viral load, CD4+ count and the CD4+/CD8+ ratio with oral KS development.

**Conclusions:** HIV viral load, CD4+ count and the CD4+/CD8+ ratio are associated with oral KS development.

**Key words:** Cancer, oral, Kaposi's sarcoma, diagnostic.

## Introduction

Kaposi's sarcoma (KS) is an uncommon, multifocal, angioproliferative lesion initially described by Moritz Kaposi in 1872 (1,2). The tumour is formed by the endothelial cells of blood and lymphatic vessels and shows a variety of clinical, epidemiological and immunophenotypic characteristics (3,4). KS was classified epidemiologically by Antman and Chang in 2000: 1) the classic form occurs in middle-aged or elderly patients, 2) the endemic type is presented in Sub-Saharan Africa, 3) the epidemic category is AIDS associated and 4) the iatrogenic type is related to immunosuppression in patients receiving anti-rejection therapy for transplanted organs (5,6). The aetiology of KS is associated with human herpesvirus-8 (HHV8) in all epidemiologic subtypes of the lesion (7,8).

KS is recognized as an AIDS-defining cancer, along with non-Hodgkin's lymphoma and invasive cervical cancer (3,8,9). Clinically, lesions may be presented in the skin, oral mucosa, gastrointestinal tract, lymph nodes and lungs (8,10). When the oral cavity is affected, lesions can demonstrate a variable morphology, from plaques to swellings with a purple or dark-brown appearance (6,11,12). In addition, KS was identified as the second most common sarcoma of the oral cavity according to a multicentre study of oral sarcomas in the Brazilian population (11).

The prognosis for people living with HIV/AIDS (PLWHA) improved with the initiation of highly active antiretroviral therapy (HAART) in the mid '90s (13-15). Despite significant advances in KS therapy, the innate immune system do not contributes significantly to treatment effectiveness (3-5). HIV viral load (HVL), CD4+ (CD4L) and CD8+ (CD8L) levels and the CD4+/CD8+ (CD4L/CD8L) ratio are all very important in the assessment of the patients' systemic condition (8,10,16,17).

According to previous literature, the association of patients' systemic condition and the development of oral KS has not been well established. Thus, the objective of this study is to evaluate the association of HVL, CD4L and CD8L and the CD4L/CD8L ratio with the development of oral KS.

## Material and Methods

### - Study design and ethical approval

This research was developed on the files from two oral pathology centres of Brazil. Samples were retrieved from the centres over a period of 12 years (from March 2008 to October 2020). The diagnosis centres were João de Barros Barreto University Hospital, Federal University of Pará, Belém/Brazil and Instituto do Câncer do Estado de São Paulo (ICESP-FMUSP), São Paulo/Brazil. Expert oral pathologists from each centre evaluated the samples. The ethics committee of the João de Barros Barreto University Hospital approved this work

(No. 3.952.288). The patients' identities remained anonymous according to the Declaration of Helsinki.

### - Samples

Patients from both control and KS groups were retrieved based on the initial diagnosis of HIV/AIDS. KS in the oral cavity were recovered, and data regarding sex, age, location, clinical aspects, HIV/KS diagnosis and laboratory findings (HVL, CD4L, CD8L and CD4L/CD8L) were retrieved. Ranges of laboratory findings were classified following Taiwo & Hassan (2010), following: HIV viral load was ranged as  $<20$ ,  $20 \leq 199$ ,  $200 \leq 999$  and  $>999$  copies/mL; CD4+ as  $\leq 200$ ,  $201-499$  and  $\geq 500$  cells/mm<sup>3</sup>; CD8+ as  $\leq 150$ ,  $150-1000$  and  $>1000$  cells/mm<sup>3</sup>; CD4+/CD8+ ratio was considered according to the mean values of all patients (18). In cases that oral KS was not confirmed, when patients refused to participate the research and when laboratory tests were not assessed represented the exclusion criteria. Lesions were diagnosed following the methods of our study group (19). For better illustration, all cases were also stained with CD34, D2-40 (podoplanin) and Prox-1.

### - Data analysis

Means and percentages are presented as descriptive statistics. Poisson regression was used to explore the role of the prevalence of immunosuppression and the association of oral KS development, exploring HVL, CD4L, CD8L and CD4L/CD8L ratio. A *P-value*  $<0.05$  was considered statistically significant. Data were analysed using IBM SPSS Statistics for Windows, version 23.0 (Armonk, NY).

## Results

A total of 62 HIV-positive patients, including 32 patients with clinical presentation of oral KS and 30 patients with no KS lesions on the body were included in this research.

Regarding patients with oral KS, a mean age of 32.6 years (range of 19–58 years old) was observed. Male patients were mostly affected, with a M:F ratio of 10.6:1. The hard palate (15 cases; 46.8%) was the main location of the lesion, followed by the alveolar ridge (6 cases; 18.7%), soft palate (6 cases; 18.7%), tongue (5 cases; 15.6%) and gums (5 cases; 15.6%). The mandible (2 cases; 6.2%), maxilla (1 case; 3.1%), lower lip (1 case; 3.1%) and upper lip (1 case; 3.1%) were less frequently affected. Lesions were presented as swellings (13 cases; 40.6%), nodules (12 cases; 37.5%), plaques (5 cases; 15.6%) and spots (2 cases; 6.2%). They showed purple (53.1%) and red colouration (15 cases; 46.8%) (Fig. 1). In addition, oral KS showed bleeding in 15 cases (46.8%) and pain in 14 cases (43.7%). The lesions were the first manifestation of HIV/AIDS in 23 cases (71.8%). Patients also showed lesions in the skin (10 cases; 31.2%), intestine (4 cases; 12.5%), stomach (4 cases; 12.5%), trachea (3 cases; 9.3%), lung (3 cases; 9.3%), eyes (1 case;



3.1%) and pharynx (1 case; 3.1%). Systemic comorbidities were observed in 16 cases (50%) and oral candidiasis (4 cases; 12.5%), bacterial infection (3 cases; 9.3%), tuberculosis (3 cases; 9.3%), oral herpes simplex (3 cases; 9.3%), pneumonia (3 cases; 9.3%), gastroenteritis (2 cases; 6.2%), syphilis (2 cases; 6.2%) and meningitis (2 cases; 6.2%) were most often seen.

Histopathological findings showed fascicular arrangement of spindle cells and extravasation of red blood cells. It was also observed blood filled slits like spaces, spindle shaped cells with prominent pleomorphism. Immunohistochemistry reactions were positive for CD34, D2-40, Prox-1 and HHV-8 in situ hybridization (Fig. 2).

The control group had a mean age of 41.6 years (range of 25–61 years), and male patients were more frequently affected than females, with a M:F ratio of 1.3:1. Oral manifestation was observed in 5 patients (16.6%), and candidiasis (3 cases; 10%), oral herpes (2 cases; 6.6%) and hairy leukoplakia (1 case; 3.3%) were the manifestations seen. Systemic comorbidities were observed in all cases, and tuberculosis (14 cases; 46.6%), meningitis (5 cases; 16.6%), neurotoxoplasmosis (5 cases; 16.6%), bacterial infection (4 cases; 13.3%), scabies (2 cases; 6.6%), pneumopathy (2 cases; 6.6%) and syphilis (2 cases; 6.6%) were the main presentations.

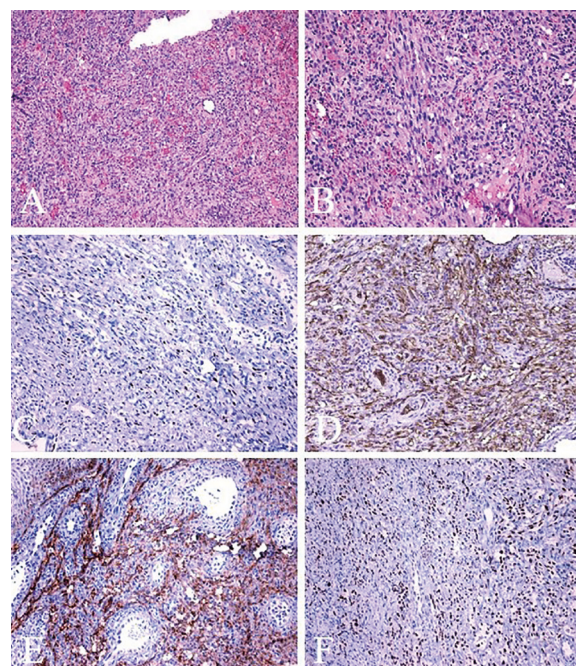

**Fig. 2:** Histopathological and immunohistochemistry analysis of oral KS. A) Proliferation of spindle cells intermixed with numerous congested blood vessels (H&E, 100x). B) Spindle cells with significant pleomorphism and presence of blood-filled slits like spaces (H&E, 200x). Immunohistochemistry reaction showing positivity for HHV-8 (DAB, 200x) (C), CD34 (DAB, 200x) (D), D2-40 (podoplanin) (DAB, 200x) (E) and Prox-1 (DAB, 200x) (F).

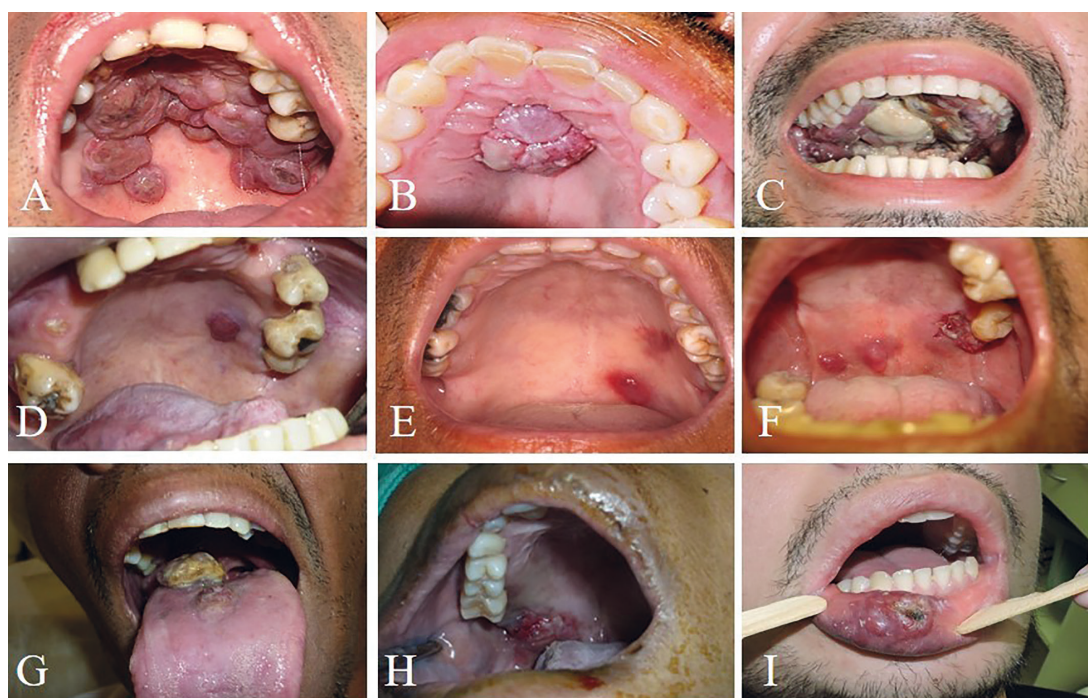

**Fig. 1:** Different clinical presentations of oral KS in the analysed patients. A) A 35-year-old male patient presented a painful swelling in the hard palate with superficial areas of necrosis. B) A 39-year-old male patient with a nodular lesion in the hard palate. C) A 31-year-old male patients demonstrated extensive bleeding and a necrotic lesion in the hard palate. D) A 58-year-old male patient presented a bleeding nodule in the hard palate. E) A 30-year-old male patient showed an asymptomatic purple spot in the hard palate. F) A 25-year-old male patient was presented with a necrotic lesion and bleeding in the hard palate associated with posterior teeth, as well as two nodules in the soft palate. G) A 23-year-old male patient demonstrated a bleeding and painful swelling in the posterior tongue with necrotic areas. H) A 41-year-old male patient was referred with an ulcerated swelling in the hard palate. I) A 25-year-old male patient presented with a painful and ulcerated lesion in the lower lip.

Laboratory findings of patients who presented oral KS evidenced a mean HVL of 149,487.6 copies/mL (range of 0–1,556,502 copies/mL), mean CD4L count of 155.9 cells/mm<sup>3</sup> (range of 2–837 cells/mm<sup>3</sup>), mean CD8L count of 944.8 cells/mm<sup>3</sup> (range of 143–3056 cells/mm<sup>3</sup>) and mean CD4L/CD8L of 0.17 cells/mm<sup>3</sup> (range of 0.01–0.70 cells/mm<sup>3</sup>). The control group showed a mean HVL of 592,295.6 copies/mL (range of 69–6,254,071 copies/mL), mean CD4L count of 112.5 cells/mm<sup>3</sup> (range of 10–540 cells/mm<sup>3</sup>), mean CD8L count

of 996.6 cells/mm<sup>3</sup> (range of 229–4557 cells/mm<sup>3</sup>) and mean CD4L/CD8L count of 0.16 cells/mm<sup>3</sup> (range of 0.01–0.57 cells/mm<sup>3</sup>) (Table 1).

Statistical analysis evidenced by the Poisson regression test for prevalence analysis that HVL (HR 95% CI: 1.6517 [1.4681–4.2033];  $p < 0.0001$ ), CD4L (HR 95% CI: 2.8058 [0.0667–8.5103];  $p < 0.0001$ ) and CD4L/CD8L ratio (HR 95% CI: 1.7613 [0.7740–2.1304];  $p < 0.0001$ ) were significantly associated with oral KS development (Table 2).

**Table 1:** Laboratory findings of the analysed patients.

	Oral KS				Control group			
	HIV Viral load (copies/mL)	CD4+ (cells/mm <sup>3</sup> )	CD8+ (cells/mm <sup>3</sup> )	CD4+/CD8+ (cells/mm <sup>3</sup> )	HIV Viral load (copies/mL)	CD4+ (cells/mm <sup>3</sup> )	CD8+ (cells/mm <sup>3</sup> )	CD4+/CD8+ (cells/mm <sup>3</sup> )
Case 1	91442	216	1399	0.15	ND	185	741	0.25
Case 2	232	131	1186	0.11	101	158	524	0.30
Case 3	156799	179	1788	0.10	4751	93	995	0.09
Case 4	233346	103	1296	0.08	205	209	1635	0.13
Case 5	0	71	410	0.17	616182	121	2134	0.06
Case 6	2495	101	1208	0.08	50024	540	1206	0.45
Case 7	144680	91	882	0.10	598890	19	257	0.07
Case 8	505865	31	652	0.05	478	98	312	0.31
Case 9	28988	57	789	0.07	587462	19	925	0.02
Case 10	402	379	600	0.63	3242533	155	586	0.26
Case 11	1556502	142	1593	0.09	6488	57	229	0.25
Case 12	289329	15	500	0.03	67783	10	229	0.04
Case 13	>500000	123	655	0.19	6254071	163	4557	0.04
Case 14	53298	23	1313	0.02	11396	57	877	0.06
Case 15	>500000	2	227	0.01	8859	103	570	0.18
Case 16	323026	5	200	0.03	24143	113	1242	0.09
Case 17	3916	71	672	0.11	49970	50	1543	0.03
Case 18	21395	674	3056	0.22	312211	35	275	0.13
Case 19	121334	99	455	0.22	114701	85	1345	0.06
Case 20	72592	31	627	0.05	581167	18	758	0.02
Case 21	313784	30	536	0.06	1629621	168	1150	0.15
Case 22	162098	143	559	0.26	259	109	2067	0.05
Case 23	0	837	1445	0.58	327000	12	1200	0.01
Case 24	137	380	1178	0.32	131519	216	2097	0.10
Case 25	101999	82	559	0.15	11025	28	259	0.11
Case 26	1211	340	1355	0.25	9107	151	526	0.29
Case 27	4359	11	853	0.01	1803218	66	504	0.13
Case 28	5708	200	1741	0.11	70272	196	343	0.57
Case 29	248412	59	599	0.10	663068	64	522	0.12
Case 30	0	66	913	0.07	69	78	292	0.27
Case 31	41006	199	845	0.24	-	-	-	-
Case 32	273	100	143	0.70	-	-	-	-

**Table 2:** Poisson regression analysis.

Laboratory findings	HR (95% CI)	P-value
HIV viral load	1.6517 (1.4681 - 4.2033)	<0.0001
CD4+	2.8058 (0.0667 - 8.5103)	<0.0001
CD8+	2.4227 (1.2668 - 7.0260)	0.3818
CD4+/CD8+	1.7613 (0.7740 - 2.1304)	<0.0001



## Discussion

Clinical and pathological information regarding oral KS is still very limited due to the diverse clinical presentation and because lesions are mostly presented in late manifestation of HIV/AIDS (4,11,19). The complete aetiopathogeneses of oral KS remains unclear, although HHV-8 represents the main etiological agent (20). The patient's immune system is evaluated by laboratory analysis of HVL, CD4L, CD8L and the CD4L/CD8L ratio, and their influence on clinical disease manifestation has been widely discussed (3,21). Thus, the objective of the study was to correlate HVL, CD4L, CD8L and the CD4L/CD8L ratio and their influence on oral KS development.

Clinically, oral KS demonstrated a male predominance, similar to previous literature (5,16). The lesions were most commonly presented in young patients and rarely affect elderly individuals, despite the increase in HIV/AIDS infection and the incidence of oral KS in patients aged 50 and over (22). When presented in the oral cavity, KS is most frequently diagnosed in the hard and soft palate (2,11). Oral tumours may present a wide diversity of presentations, varying from single spots to bleeding, painful and necrotic swellings (2,19). They also may present colour alteration in the buccal mucosa due to their angiogenic origin, ranging from red to purple lesions (5,7,8,19).

The systemic affliction of HIV/AIDS patients generally causes, besides the oral cavity, development of KS in the skin, gastrointestinal and respiratory complex, consistent with the findings of the present study (22). Systemic conditions commonly associated with immunocompromised patients were also observed, including oral presentation of oral candidiasis and herpes simplex, as well as systemic diseases including tuberculosis, pneumonia, gastroenteritis, syphilis and meningitis (6,18,19).

Medical follow-ups of PLWHA generally involve a multidisciplinary assessment based on laboratory findings, including HVL, CD4L, CD8L and CD4L/CD8L, and other complementary exams when necessary (23,24). However, an increase in the number of reports of oral KS as the first manifestation of HIV/AIDS has been shown, consistent with the findings of our study that 71.8% of patients showed oral lesions as the first manifestation of the disease (16,17).

Thus, laboratory exams may be presented as a good option to evaluate patients' systemic condition (8,10,15). The goal of this study was to explore the association of HVL, CD4L, CD8L and CD4L/CD8L ratio and oral KS development compared with a control group with no lesions on the body. Interestingly, HVL, CD4L and CD4L/CD8L ratio showed significant results when compared with the control group, demonstrated significant weight of the association of these variables with

KS development. Rezende *et al.* (25) observed a relationship of HVL with AIDS-related KS, resulting in a significant relationship of HVL and upper gastrointestinal KS, consistent with our findings. Many studies have explored the association of CD4L cell count with AIDS-related KS, and they showed a significant correlation of KS development when a CD4L  $\leq 200$  cells/mm<sup>3</sup> was observed, similar to our results (26,27). In addition, Poizot-Martin *et al.* (26) reported that a CD4L/CD8L  $\leq 0.5$  increased the risk of development of KS, corroborating our results as we showed a significant higher probability of developing oral KS with altered CD4L/CD8L levels. Hence, the clinical significance of HVL, CD4L count and the CD4L/CD8L ratio is noteworthy in the development of oral KS.

More recently, KS genomics has gained attention over the past decades due to its remarkable pathogenic mechanisms. The association of the HHV-8 genome and KS development has been explored worldwide (27). It has been shown that more than 80 genes are expressed in the regulated transcriptional program that promotes latency with very limited viral expression or supports lytic replication with the production of progeny virions (28,29). The cellular tropism of HHV-8 in KS includes epithelial, endothelial and B cells and more recently has been expanded to include neurons (29,30).

The present study showed a significant result of oral KS development and its association with HVL, CD4L count and the CD4L/CD8L ratio. Despite the limitations on the number of patients to validate the current results, this is the first study to explore laboratory findings and oral KS development as an alternative method to improve diagnostic accuracy. Additionally, knowledge of the influence of other etiologic factors is important to better establish the etiopathogenesis and pathogenesis of the disease, as well as to determine the gene alterations related to KS development.

## References

1. Semango GP, Charles RM, Swai CI, Mremi A, Amsi P, Sonda T, *et al.* Prevalence and associated risk factors for Kaposi's sarcoma among HIV-positive patients in a referral hospital in Northern Tanzania: a retrospective hospital-based study. *BMC Cancer*. 2018;18:1258.
2. Agaimy A, Mueller SK, Harrer T, Bauer S, Thompson LDR. Head and neck Kaposi sarcoma: clinicopathological analysis of 11 cases. *Head Neck Pathol*. 2018;12:511-6.
3. Bhutani M, Polizzotto MN, Uldrick TS, Yarchoan R. Kaposi sarcoma-associated herpesvirus-associated malignancies: epidemiology, pathogenesis, and advances in treatment. *Semin Oncol*. 2015;42:223-46.
4. Benevenuto de Andrade BA, Ramirez-Amador V, Anaya-Saavedra G, Martinez-Mata G, Fonseca FP, Graner E, *et al.* Expression of PROX-1 in oral Kaposi's sarcoma spindle cells. *J Oral Pathol Med*. 2014;43:132-6.
5. Garzino-Demo P, Mettus A, Passalacqua F, Vittone F, Ramieri G. Oral localization of Kaposi sarcoma: clinical presentation and conservative management. *J Craniofac Surg*. 2017;28:e545-e7.
6. Gupta K, Tun A, Gupta A, Berkowitz LB, Anwar R, Liu Y, *et al.* A case of classic Kaposi sarcoma in an immunocompetent human im-

- munodeficiency virus-negative Dominican man. *SAGE Open Med Case Rep.* 2020;8:2050313X20938249.
7. Khammissa RA, Pantanowitz L, Feller L. Oral HIV-associated Kaposi sarcoma: a clinical study from the Ga-Rankuwa area, South Africa. *AIDS Res Treat.* 2012;2012:873171.
  8. Pantanowitz L, Khammissa RA, Lemmer J, Feller L. Oral HIV-associated Kaposi sarcoma. *J Oral Pathol Med.* 2013;42:201-7.
  9. Sullivan RJ, Pantanowitz L, Casper C, Stebbing J, Dezube BJ. HIV/AIDS: epidemiology, pathophysiology, and treatment of Kaposi sarcoma-associated herpesvirus disease: Kaposi sarcoma, primary effusion lymphoma, and multicentric Castleman disease. *Clin Infect Dis.* 2008;47:1209-15.
  10. Solivetti FM, Elia F, Latini A, Cota C, Cordiali-Fei P, Di Carlo A. AIDS-Kaposi Sarcoma and Classic Kaposi Sarcoma: are different ultrasound patterns related to different variants?. *J Exp Clin Cancer Res.* 2011;30:40.
  11. de Carvalho WRS, de Souza LL, Pontes FSC, Uchôa DCC, Corrêa DL, de Cáceres CVBL, *et al.* A multicenter study of oral sarcomas in Brazil. *Oral Dis.* 2020;26:43-52.
  12. Dai L, Qin Z, Defee M, Toole BP, Kirkwood KL, Parsons C. Kaposi sarcoma-associated herpesvirus (KSHV) induces a functional tumor-associated phenotype for oral fibroblasts. *Cancer Lett.* 2012;318:214-20.
  13. Lepone LM, Rappocciolo G, Piazza PA, Campbell DM, Jenkins FJ, Rinaldo CR. Regulatory T cell effect on CD8+ T cell responses to human herpesvirus 8 infection and development of Kaposi's sarcoma. *AIDS Res Hum Retroviruses.* 2017;33:668-74.
  14. Robey RC, Lagos D, Gratrix F, Henderson S, Matthews NC, Vart RJ, *et al.* The CD8 and CD4 T-cell response against Kaposi's sarcoma-associated herpesvirus is skewed towards early and late lytic antigens. *PLoS One.* 2009;4:e5890.
  15. Park LS, Hernández-Ramírez RU, Silverberg MJ, Crothers K, Dubrow R. Prevalence of non-HIV cancer risk factors in persons living with HIV/AIDS: a meta-analysis. *AIDS.* 2016;30:273-91.
  16. Dubrow R, Qin L, Lin H, Hernández-Ramírez RU, Neugebauer RS, Leyden W, *et al.* Association of CD4+ T-cell count, HIV-1 RNA viral load, and antiretroviral therapy with Kaposi sarcoma risk among HIV-infected persons in the United States and Canada. *J Acquir Immune Defic Syndr.* 2017;75:382-90.
  17. Crum-Cianflone NF, Hullsiek KH, Ganesan A, Weintrob A, Okulich JF, Agan BK. Infectious Disease Clinical Research Program HIV Working Group. Is Kaposi's sarcoma occurring at higher CD4 cell counts over the course of the HIV epidemic?. *AIDS.* 2010;24:2881-3.
  18. Taiwo OO, Hassan Z. The impact of Highly Active Antiretroviral Therapy (HAART) on the clinical features of HIV-related oral lesions in Nigeria. *AIDS Res Ther.* 2010;7:19.
  19. Guedes PTL, Pontes FSC, Prado-Ribeiro AC, Rodrigues-Oliveira L, Brandão TB, de Souza LL, *et al.* HIV Positive Patients with oral Kaposi's Sarcoma: An Overall Survival Analysis Of 31 Patients. *Oral Surg Oral Med Oral Pathol Oral Radiol.* 2021;131:702-10.
  20. Little RF, Uldrick TS. Are there clues to oral Kaposi sarcoma-associated herpesvirus shedding and Kaposi sarcoma oncogenesis in the oral microbiome?. *J Infect Dis.* 2020;221:1226-28.
  21. Volkow P, Cesarman-Maus G, Garciadiego-Fossas P, Rojas-Marin E, Cornejo-Juárez P. Clinical characteristics, predictors of immune reconstitution inflammatory syndrome and long-term prognosis in patients with Kaposi sarcoma. *AIDS Res Ther.* 2017;14:30.
  22. Speicher DJ, Wanzala P, D'Lima M, Njiru A, Chindia M, Dimba E, *et al.* Diagnostic challenges of oral and cutaneous Kaposi's sarcoma in resource-constrained settings. *J Oral Pathol Med.* 2015;44:842-9.
  23. Gonçalves PH, Uldrick TS, Yarchoan R. HIV-associated Kaposi sarcoma and related diseases. *AIDS.* 2017;31:1903-16.
  24. Gonçalves PH, Ziegelbauer J, Uldrick TS, Yarchoan R. Kaposi sarcoma herpesvirus-associated cancers and related diseases. *Curr Opin HIV AIDS.* 2017;12:47-56.
  25. Rezende RE, Kahwage RL, da Costa TV, Machado AA, Brunaldi MO, Kemp R, *et al.* Upper gastrointestinal Kaposi's sarcoma in HIV-infected patients: ten years of endoscopy observation at a single Brazilian center. *Int J Infect Dis.* 2015;39:110-5.
  26. Poizot-Martin I, Lions C, Cheret A, Rey D, Duvivier C, Jacomet C, *et al.* Kaposi sarcoma in people living with HIV: incidence and associated factors in a French cohort between 2010 and 2015. *AIDS.* 2020;34:569-77.
  27. Dupont C, Vasseur E, Beauchet A, Aegerter P, Berthé H, de Truchis P, *et al.* Long-term efficacy on Kaposi's sarcoma of highly active antiretroviral therapy in a cohort of HIV-positive patients. *CISIH 92.* Centre d'information et de soins de l'immunodéficience humaine. *AIDS.* 2000;14:987-93.
  28. Zhang P, Wang J, Zhang X, Wang X, Jiang L, Gu X. Identification of AIDS-associated Kaposi sarcoma: a functional genomics approach. *Front Genet.* 2020;10:1376.
  29. Veettil MV, Bandyopadhyay C, Dutta D, Chandran B. Interaction of KSHV with host cell surface receptors and cell entry. *Viruses.* 2014;6:4024-46.
  30. Uppal T, Banerjee S, Sun Z, Verma SC, Robertson ES. KSHV LANA—the master regulator of KSHV latency. *Viruses.* 2014;6:4961-98.

#### Funding

None declared.

#### Conflict of interest

The authors declare they have no conflict of interest.

#### Ethics

We received the consent of each patient to participate in the present study. The ethics committee of the João de Barros Barreto University Hospital approved this work (No. 3.952.288).

#### Authors contributions

Conception and design: RHAS, ACPR, TBB, MAL, ARSS, JCM, OPA, FSCP and HARP.

Provision of study materials and/or patients: RHAS, BWGA, JCM, TTG, FSCP and HARP.

Data collection and assembly: RHAS, LLS, PTLG, ACPR, LRO, TBB, BWGA, MAL, ARSS, FSCP and HARP.

Data analyses and interpretation: RHAS, LLS, TTG, FSCP and HARP.

Manuscript writing: RHAS, LLS, FSCP and HARP.

Final approval of manuscript: The final version of this manuscript has been approved by all authors.