

UNIVERSIDADE ESTADUAL DE CAMPINAS
SISTEMA DE BIBLIOTECAS DA UNICAMP
REPOSITÓRIO DA PRODUÇÃO CIENTÍFICA E INTELLECTUAL DA UNICAMP

Versão do arquivo anexado / Version of attached file:

Versão do Editor / Published Version

Mais informações no site da editora / Further information on publisher's website:

https://www.scielo.br/scielo.php?script=sci_arttext&pid=S1413-86702018000200153

DOI: 10.1016/j.bjid.2018.02.004

Direitos autorais / Publisher's copyright statement:

©2018 by Elsevier. All rights reserved.

DIRETORIA DE TRATAMENTO DA INFORMAÇÃO

Cidade Universitária Zeferino Vaz Barão Geraldo

CEP 13083-970 – Campinas SP

Fone: (19) 3521-6493

<http://www.repositorio.unicamp.br>



The Brazilian Journal of INFECTIOUS DISEASES

www.elsevier.com/locate/bjid



Clinical image

Rocky Mountain spotted fever: brain imaging findings

Bruna Melo Coelho Loureiro^{a,*}, Fabiano Reis^a, Grazielly de Fátima Pereira^b, Cristina Alba Lalli^b

^a Universidade Estadual de Campinas, Departamento de Radiologia e Diagnóstico por Imagem, Campinas, SP, Brazil

^b Universidade Estadual de Campinas, Departamento de Clínica Médica, Campinas, SP, Brazil



ARTICLE INFO

Article history:

Received 26 December 2017

Accepted 14 February 2018

Available online 1 March 2018

A 19-year-old male presented with asthenia, abdominal pain, vomiting, fever, jaundice, and rash. The patient quickly progressed to severe shock, purple lower limbs and toes necrosis. The diagnosis of *Rickettsia* spp (gene regions surveyed gltA (TaqMan) and internal control of the human RNase P reaction) was made by PCR (polymerase chain reaction) of serum sample. Serial serology, with indirect immunofluorescence, also turned out positive with increasing IgG titers, initially <1/64 and then >1/256 two weeks later. The patient went on to present nystagmus and conjugate eye deviation. Magnetic resonance imaging (MRI) identified: multiple foci of marked hypointensity on susceptibility weighted imaging (SWI), evidenced in the corpus callosum, deep white matter, bilateral basal ganglia, thalamus and middle cerebellar peduncles, compatible with hemosiderin deposits, possibly petechial hemorrhages (Fig. 1). Foci of hyperintensity were observed on T2/FLAIR weighted images in the semiovale centrum, deep white matter and periventricular regions (Figs. 2 and 3). The patient was treated with chloramphenicol but progressed with extremity necrotic lesions, requiring bilateral transmetal amputation of toes and at the proximal phalanx of sec-

ond, third, fourth, and fifth fingers of the right hand. He was discharged after 55 days of hospitalization for outpatient follow-up.

Rocky mountain spotted fever in Brazil still has high mortality rates (20–30%) when compared to other countries. It is an acute febrile infectious disease, caused by a Gram-negative coccobacillus of the *Rickettsia* genus (obligate intracellular bacterium), usually transmitted by infected tick bites. Early diagnosis and treatment are essential to avoid more severe forms of the disease, including neurological involvement.¹

Dissemination to the central nervous system (CNS) occurs by hematogenous spread, with invasion of arterioles and capillaries, leading to inflammation and rupture of the blood–brain barrier. The possible findings on MRI include meningeal enhancement, varying degrees of swelling and periventricular and subcortical infarction, secondary to vasculitis, which tend to occur in a perivascular distribution, as observed in this case (which can mimic demyelinating disease).^{2,3} The CT scans of the head can be normal or show diffuse white matter changes, sulcal effacement and/or focal hypodensities consistent with infarctions.⁴ However, MRI is the exam that better characterizes CNS involvement in this entity, evidencing both multifocal hemorrhages and the foci of white matter changes due to vasculitis.

* Corresponding author.

E-mail address: bruna_mcl@hotmail.com (B.M. Loureiro).

<https://doi.org/10.1016/j.bjid.2018.02.004>

1413-8670/© 2018 Sociedade Brasileira de Infectologia. Published by Elsevier Editora Ltda. This is an open access article under the CC BY-NC-ND license (<http://creativecommons.org/licenses/by-nc-nd/4.0/>).

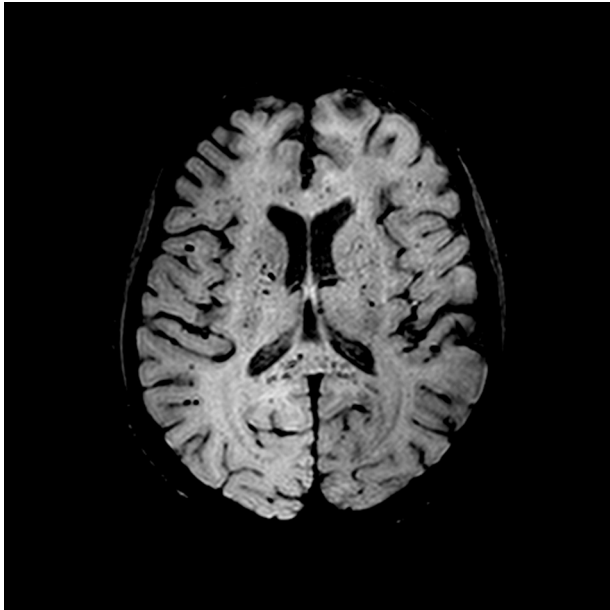

Fig. 1 – Magnetic resonance axial SWI (Susceptibility weighted imaging), at the level of the basal ganglia, shows multiple hypointense foci suggestive of petechial hemorrhages or possibly microthrombi in the white matter (subcortical and within the corpus callosum) and internal capsules and basal ganglia.

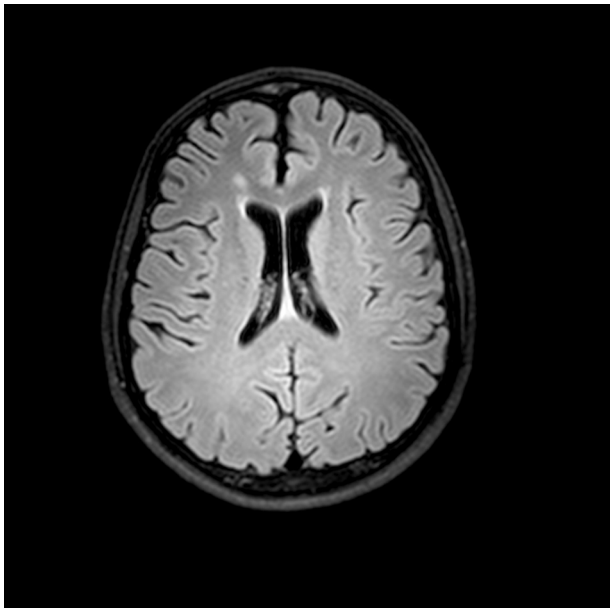

Fig. 2 – Magnetic resonance axial FLAIR-weighted image, at the level of the bodies of the lateral ventricles, shows a hyperintense lesion in the right periventricular white matter.

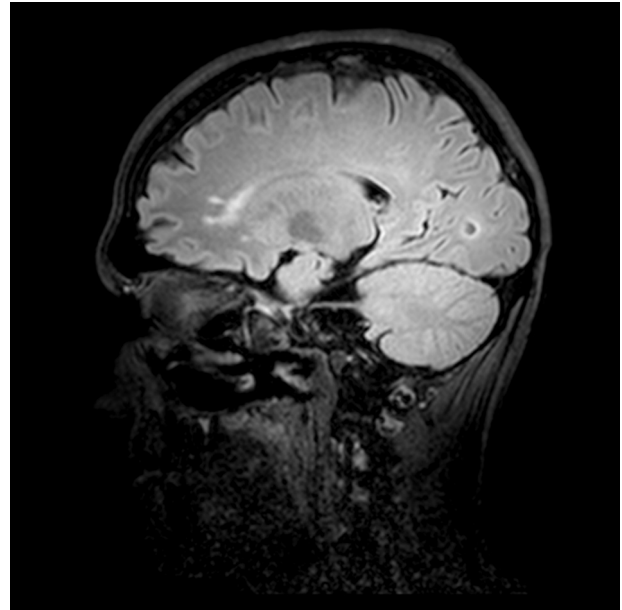

Fig. 3 – Magnetic resonance sagittal FLAIR weighted image, shows hyperintense foci in the anterior portion of the corpus callosum.

Considering that perivascular inflammatory response is the most important pathophysiology aspect of Rocky Mountain spotted fever vasculitis, similar CNS MRI findings have been described in other infectious diseases also known to cause perivascular inflammation, such as cryptococcosis and Lyme disease encephalitis.^{5,6}

Conflicts of interest

The authors declare no conflicts of interest.

REFERENCES

1. Araújo RP, Navarro MBMA, Cardoso TAO. Febre maculosa no Brasil: estudo da mortalidade para a vigilância epidemiológica. Spotted fever in Brazil: mortality study for epidemiological surveillance. *Cad Saúde Colet.* 2016;24:339–46. Rio de Janeiro.
2. Crapp S, Harrar D, Strother M, Wushensky C, Pruthi S. Rocky Mountain spotted fever: 'starry sky' appearance with diffusion-weighted imaging in a child. *Pediatr Radiol.* 2012;42:499–502.
3. Kontzialis M, Zamora CA. Teaching NeuroImages: Starry-sky appearance in Rocky Mountain spotted fever. *Neurology.* 2015;85:e93.
4. Sun LR, Huisman TA, Yeshokumar AK, Johnston MV. Ongoing cerebral vasculitis during treatment of Rocky Mountain spotted fever. *Pediatr Neurol.* 2015;53:434–8.
5. Tien RD, Chu PK, Hesselink JR, Duberg A, Wiley C. Intracranial cryptococcosis in immunocompromised patients: CT and MR findings in 29 cases. *Am J Neuroradiol.* 1991;12:283–9.
6. Fernandez RE, Rothberg M, Ferencz G, Wujack D. Lyme disease of the CNS: MR imaging findings in 14 cases. *Am J Neuroradiol.* 1990;11:479–81.